

Les pièges d'une anatomie coronaire anormale

Pierre Aubry (Paris), Patrick Dupouy (Antony), Warda Ferrag (Paris),
Xavier Halna du Fretay (Aran), Fabien Hyafil (Paris), Jean-Michel Juliard (Paris),
Phalla Ou (Paris), Jean-Pierre Laissy (Paris)
pour le groupe ANOCOR

Deux situations

- SCA avec geste interventionnel nécessaire sur une coronaire ectopique : **difficultés techniques**
- Prise en charge d'une coronaire ectopique : **difficultés d'interprétation et de choix thérapeutique**

Connexions ectopiques proximales

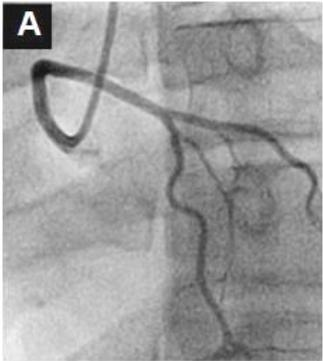

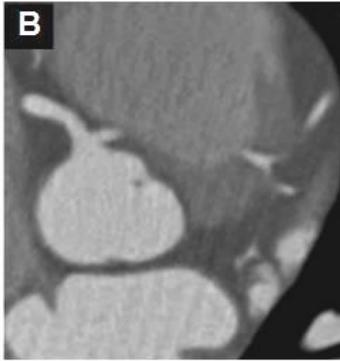

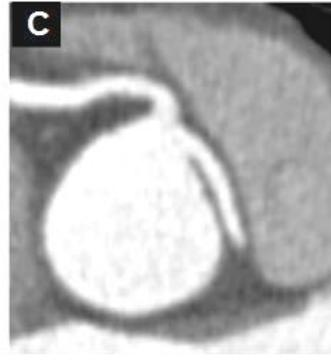

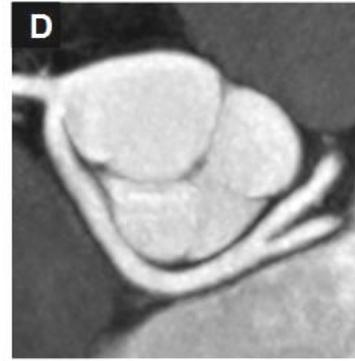

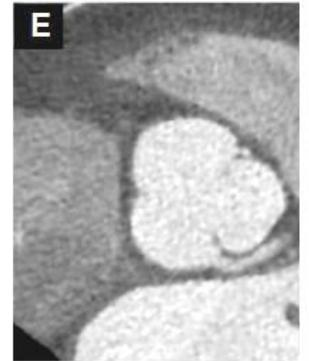

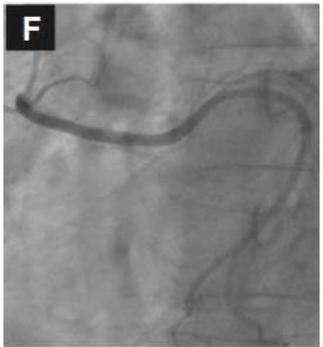

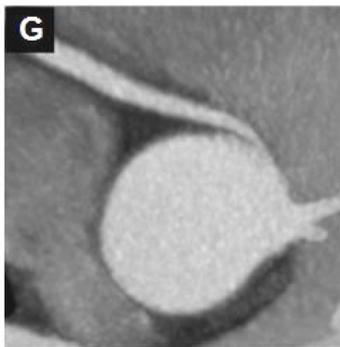

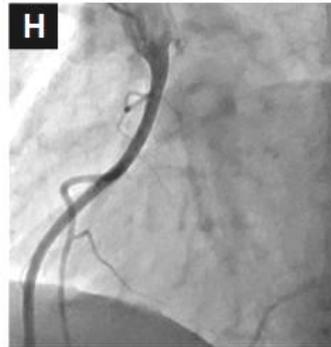

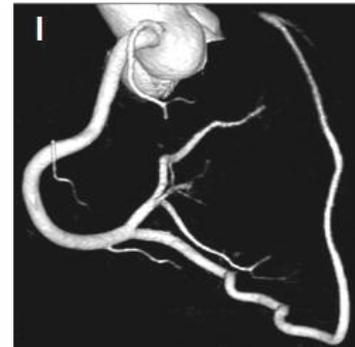

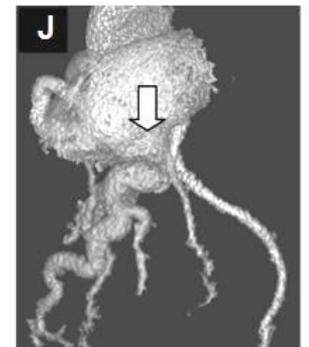

SCA et artère coronaire ectopique

Mr S. 67 ans
Tabagisme
Douleur thoracique
OAP
Akinésie antérieure



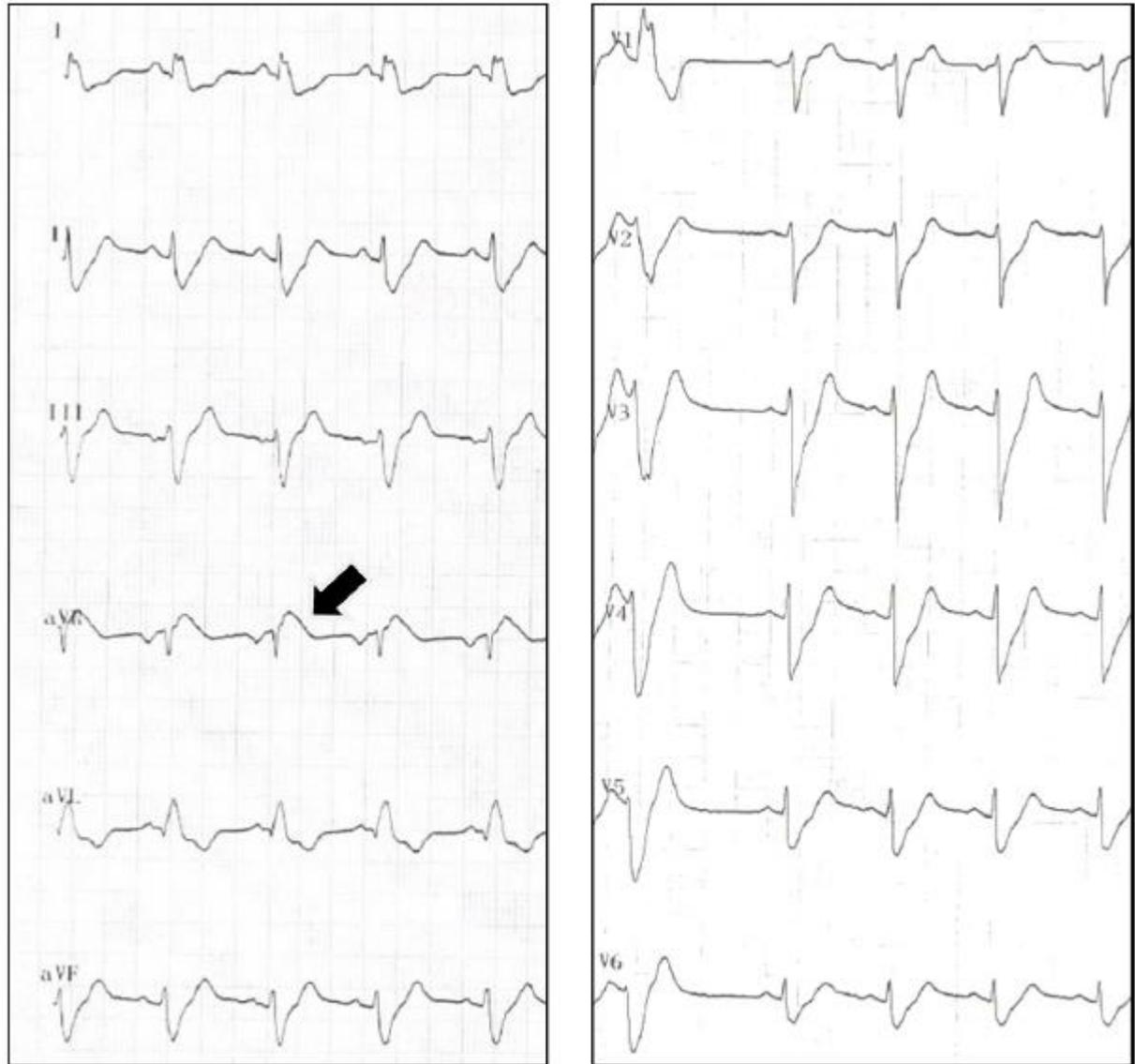

SCA et artère coronaire ectopique



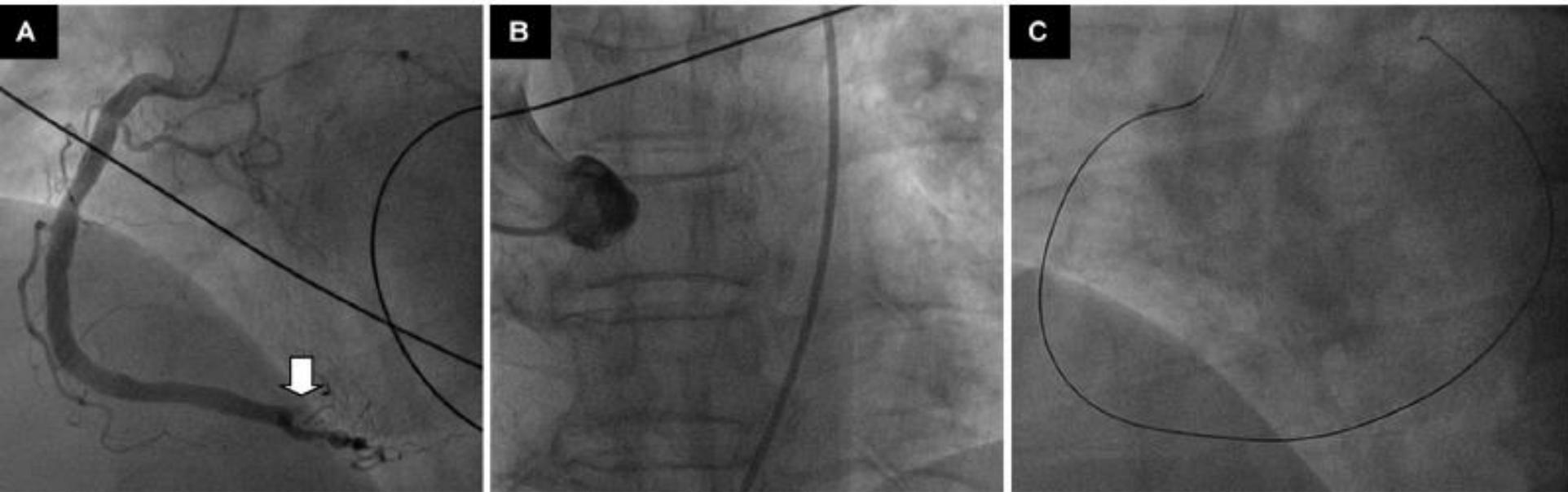

SCA et artère coronaire ectopique



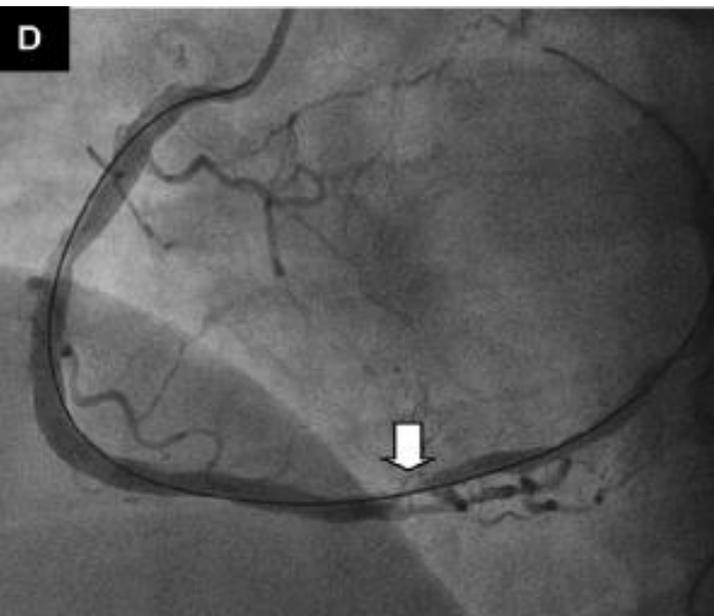

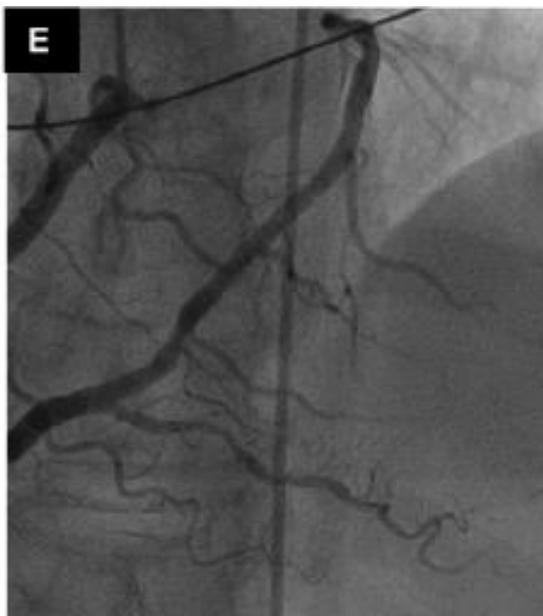

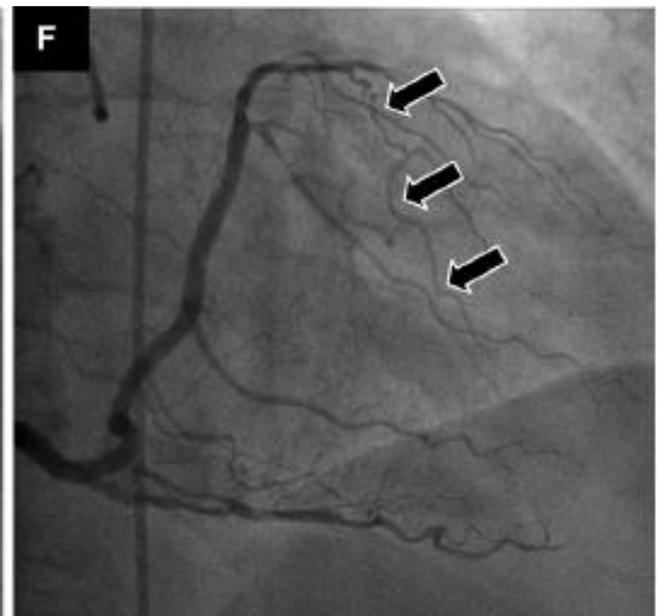

SCA et artère coronaire ectopique

TABLE 1 Demographic and angiographic characteristics of the ANOCOR cohort

Parameters	
Number of subjects, n	472
Mean age, y (SD)	63 (13)
Gender male, %	76.2
Invasive CA alone, n (%)	297 (62.9)
Computed tomography CA alone, n (%)	20 (4.3)
Invasive + computed tomography CA, n (%)	155 (32.8)
Total number of anomalous connections	496
Type of artery	
Left main, n (%)	60 (12.1)
Left anterior descending, n (%)	27 (5.4)
Circumflex, n (%)	235 (47.4)
Right, n (%)	165 (33.3)
Other, n (%)	9 (1.8)
Site of connection	
Opposite sinus or contralateral artery, n (%)	451 (90.8)
Appropriate sinus	4 (0.8)
Noncoronary sinus	2 (0.4)
High take off ascending aorta	29 (6.0)
Single coronary artery	6 (1.2)
Pulmonary artery	4 (0.8)
Initial course	
Prepulmonary, n (%)	30 (6.0)
Retropulmonary, n (%)	46 (9.3)
Preaortic, n (%)	154 (31.1)
Retroaortic, n (%)	242 (48.8)
Other, n (%)	7 (1.4)
Normal, n (%)	14 (2.8)
Undetermined, n (%)	3 (0.6)

Abbreviations: CA, coronary angiography; SD, standard deviation.

Registry

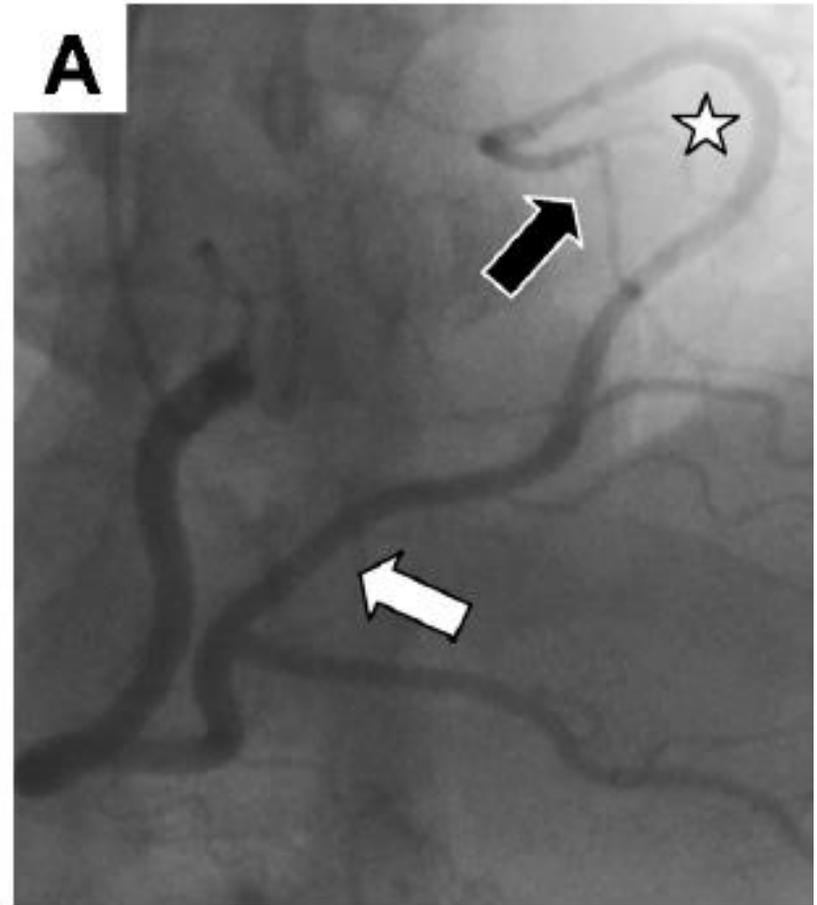

Koutsoukis A. Congenit Heart Dis 2017

Modifications morphologiques d'une artère coronaire ectopique



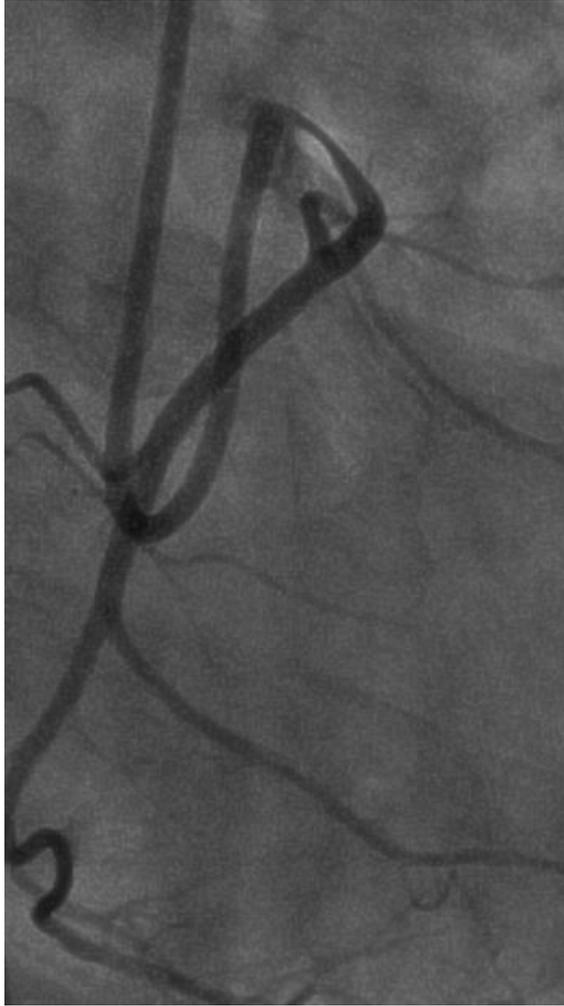

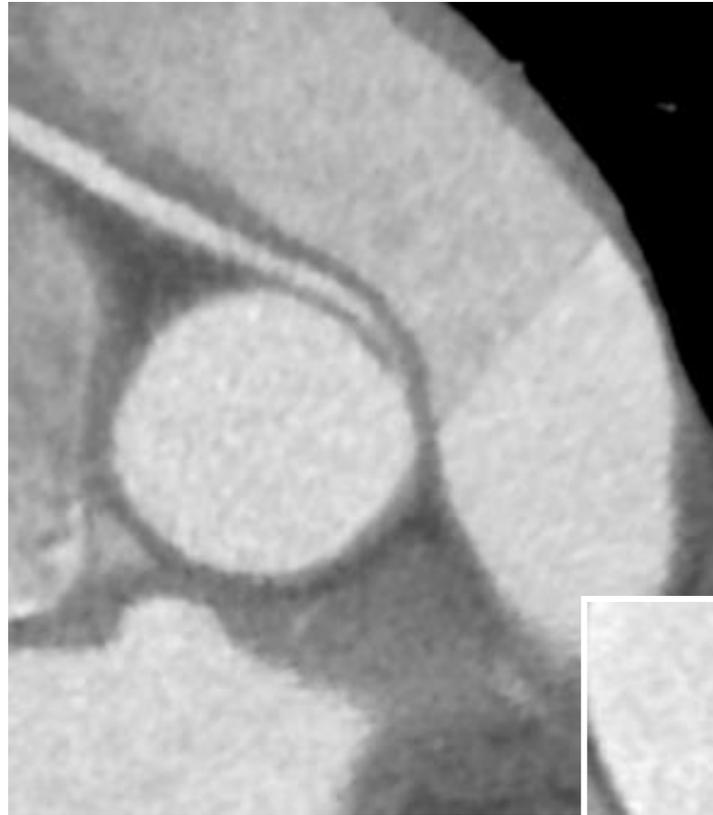

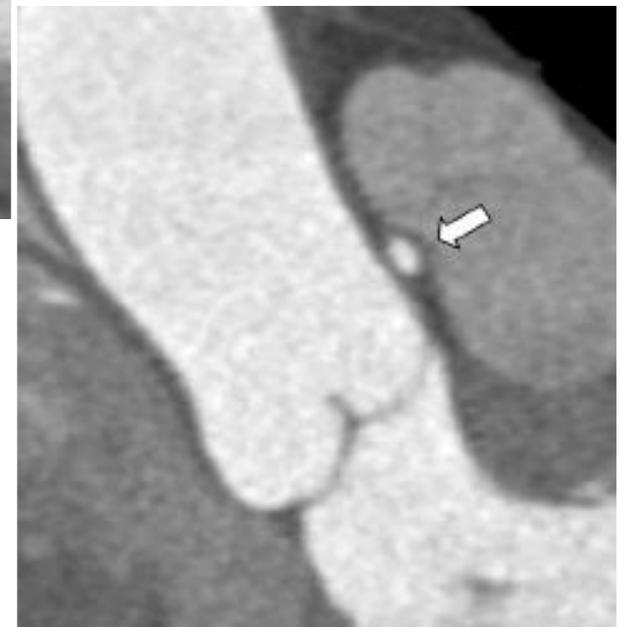

Modifications morphologiques d'une artère coronaire ectopique

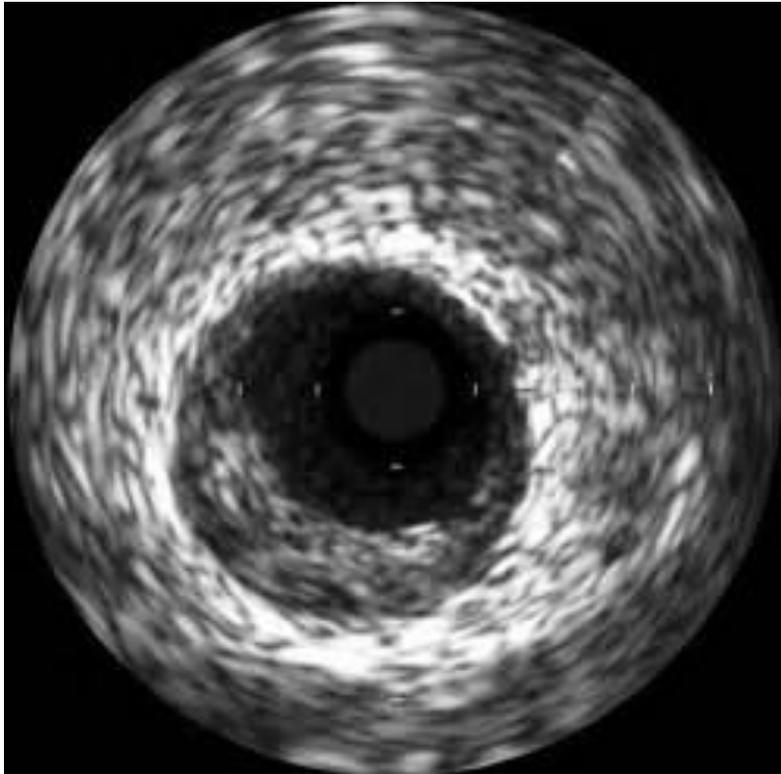

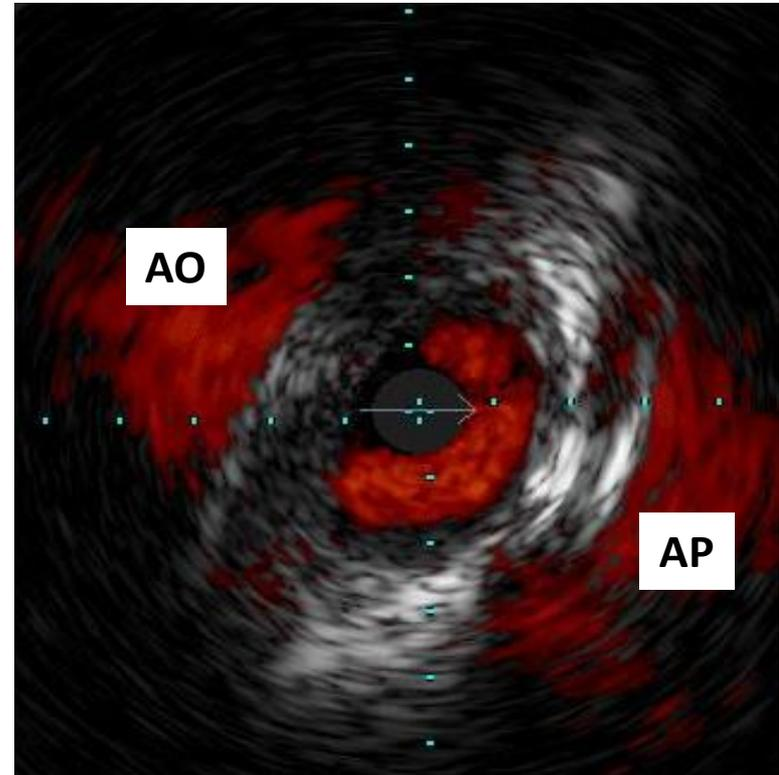

Modifications morphologiques d'une artère coronaire ectopique

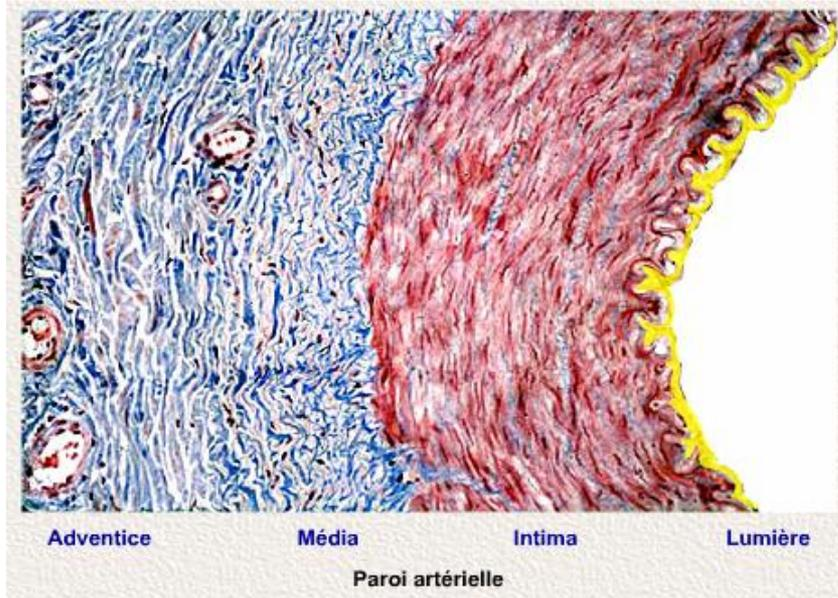

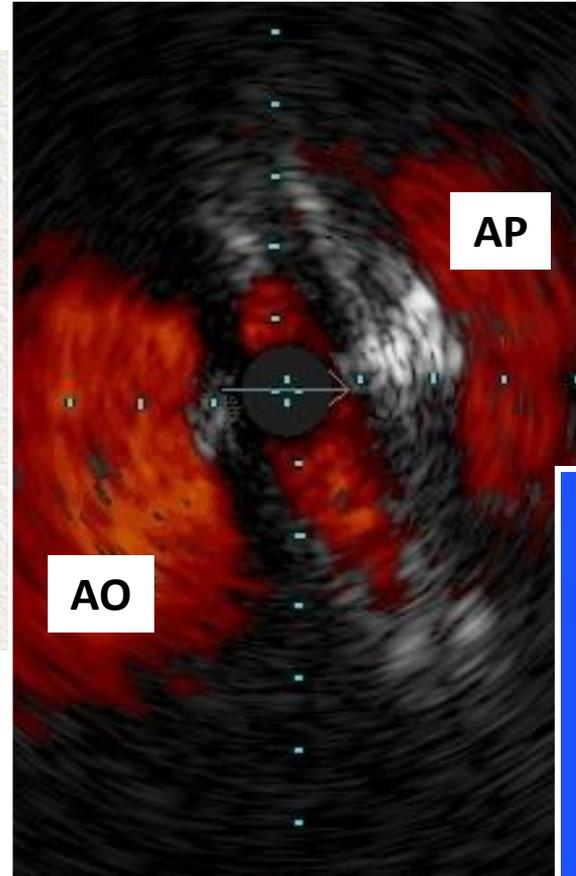

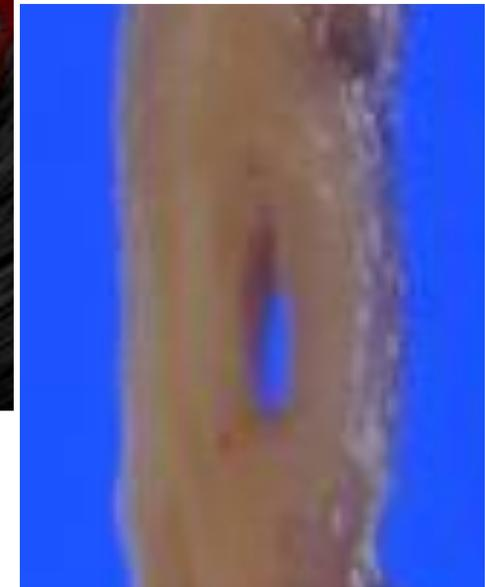

Hata Y et al.
Cardiovasc Pathol 2014

connexions coronaires normales



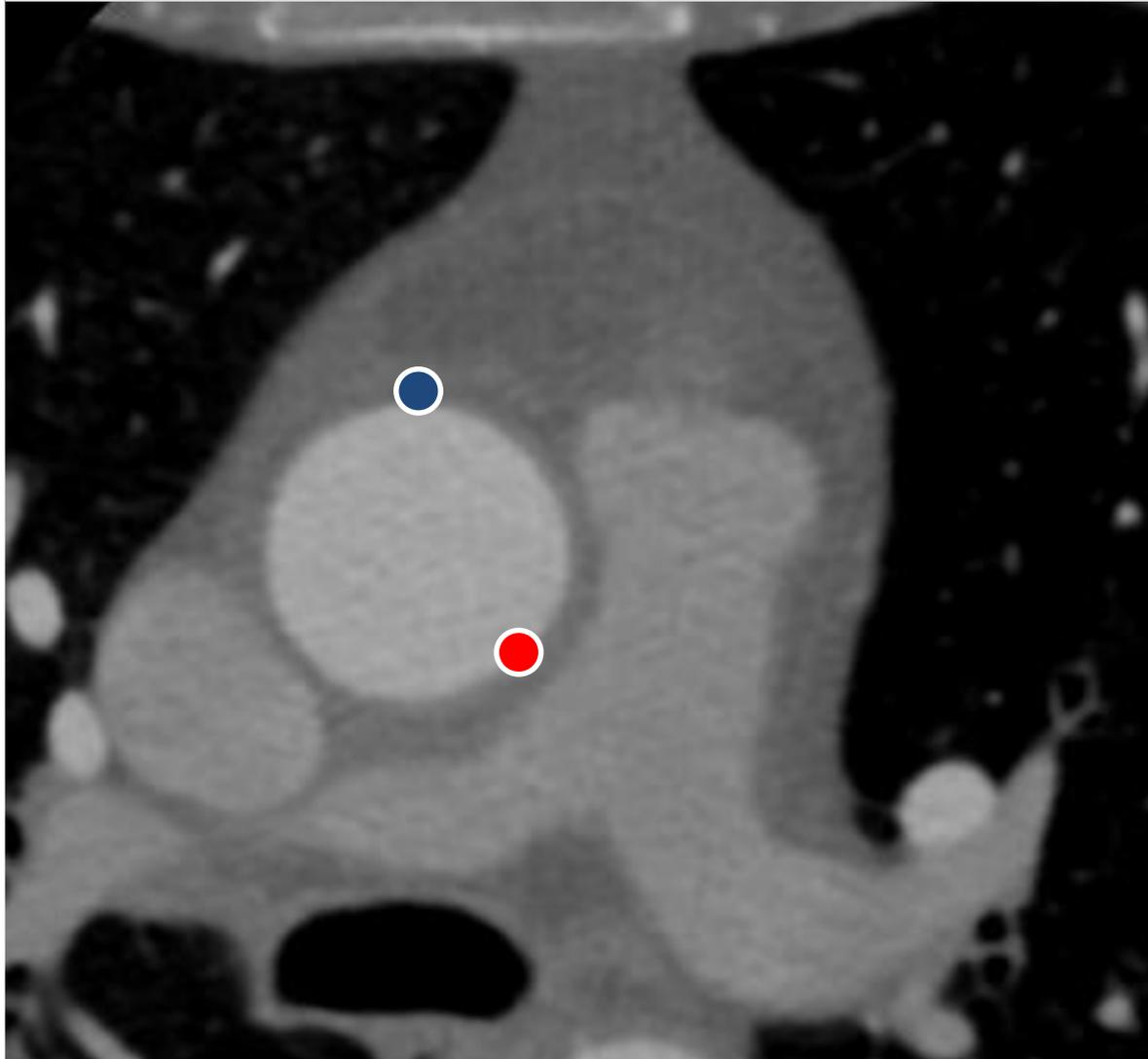

connexion ectopique droite



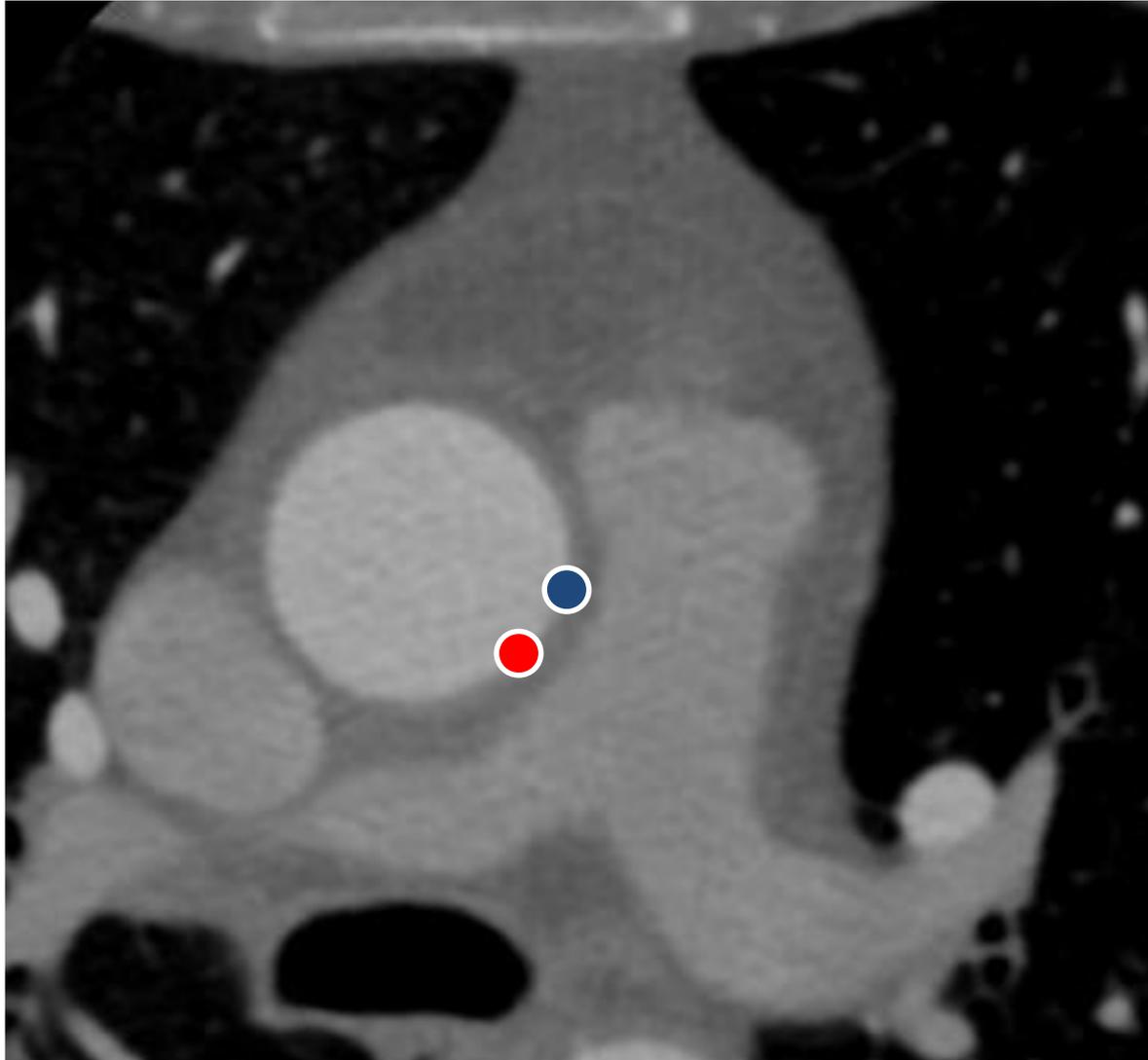

connexion ectopique droite



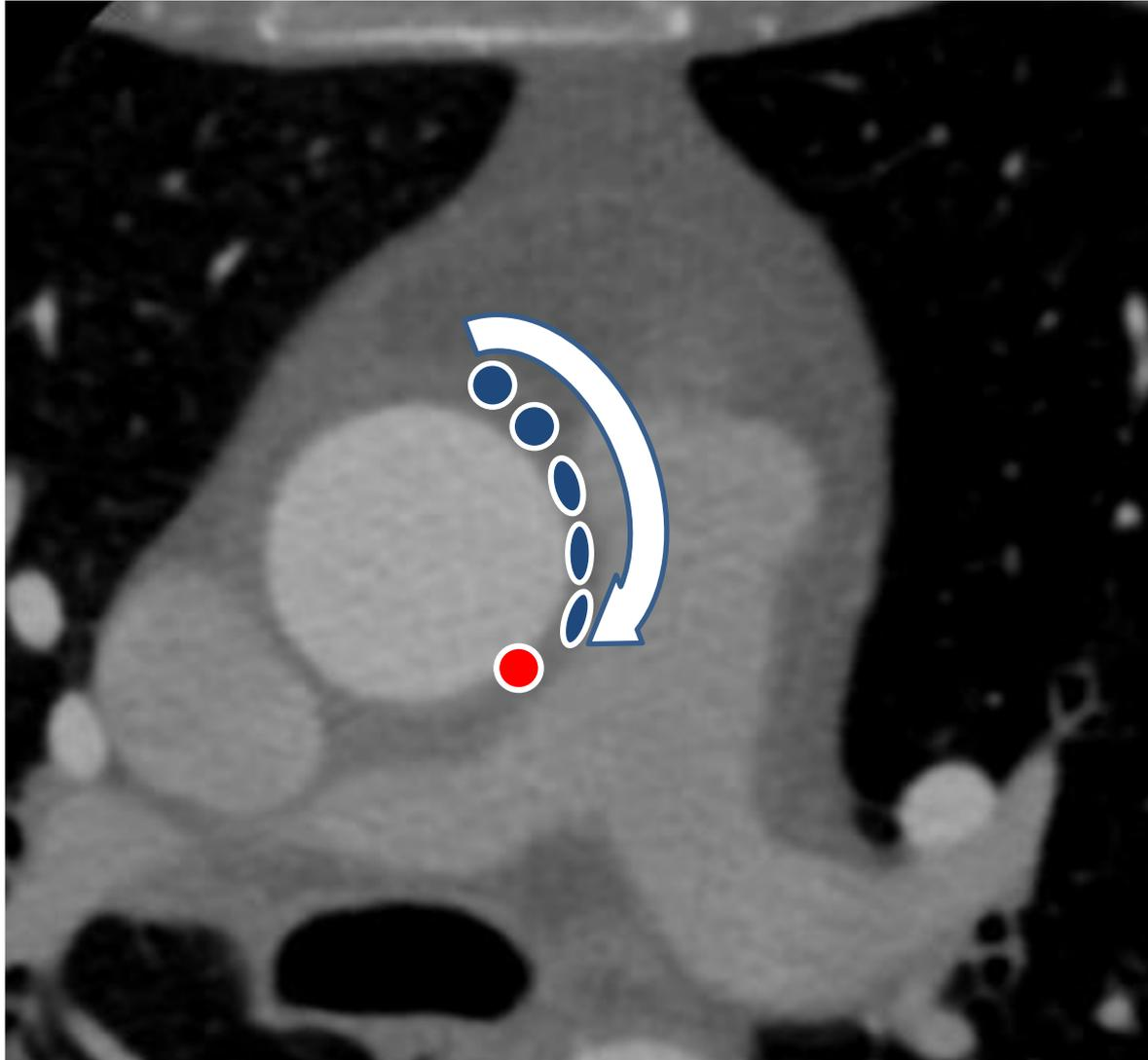

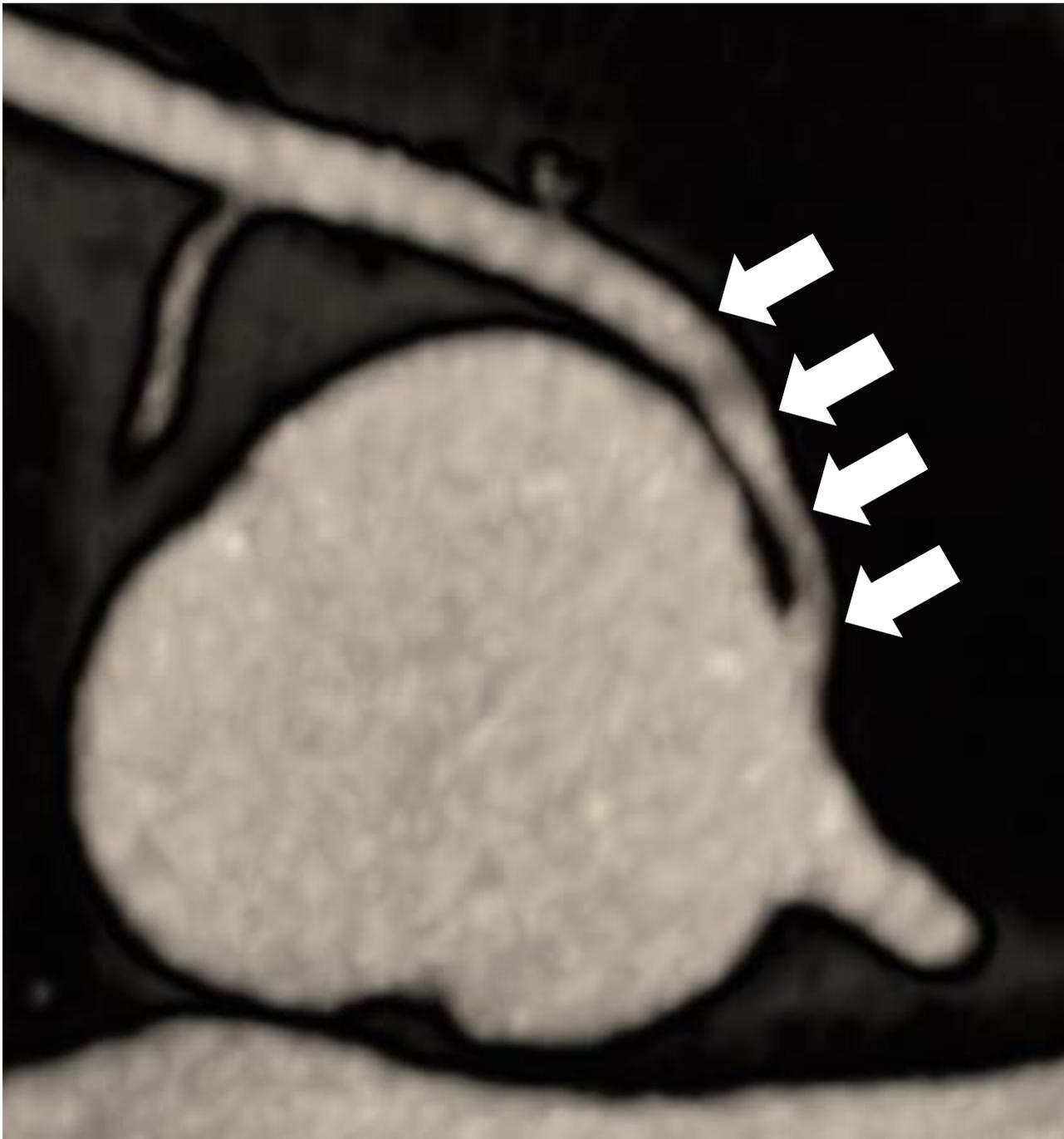

connexion ectopique droite (échographie endocoronaire)

extramural



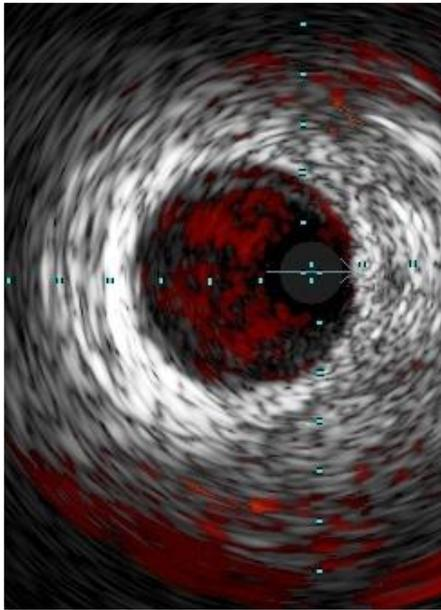

juxtamural



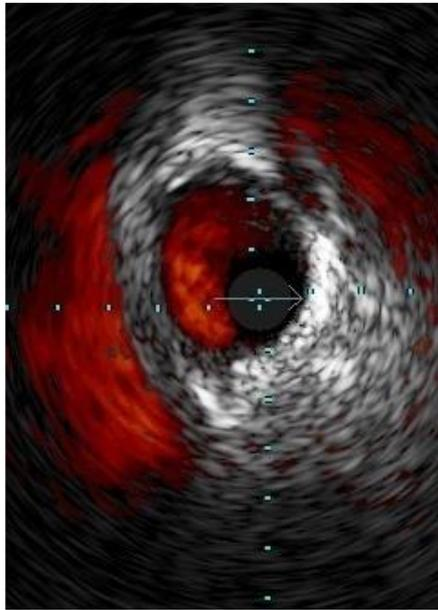

intramural

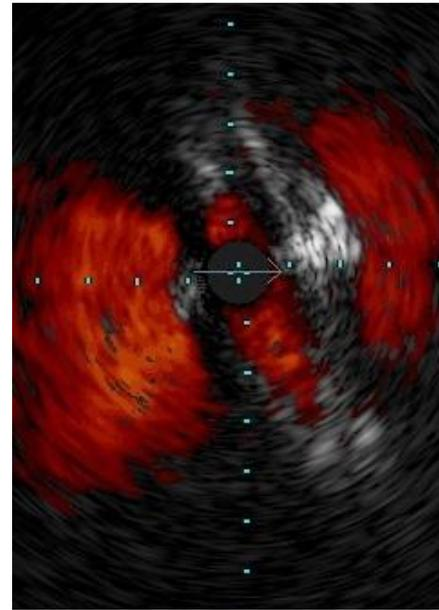

ostium



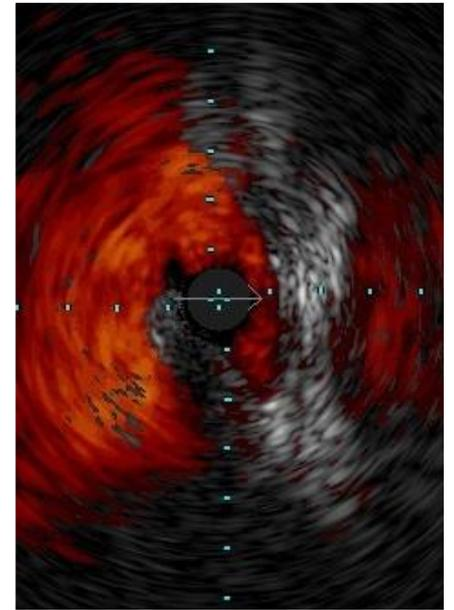

Classification d'une artère coronaire ectopique

formes à risque mort subite/ischémie myocardique



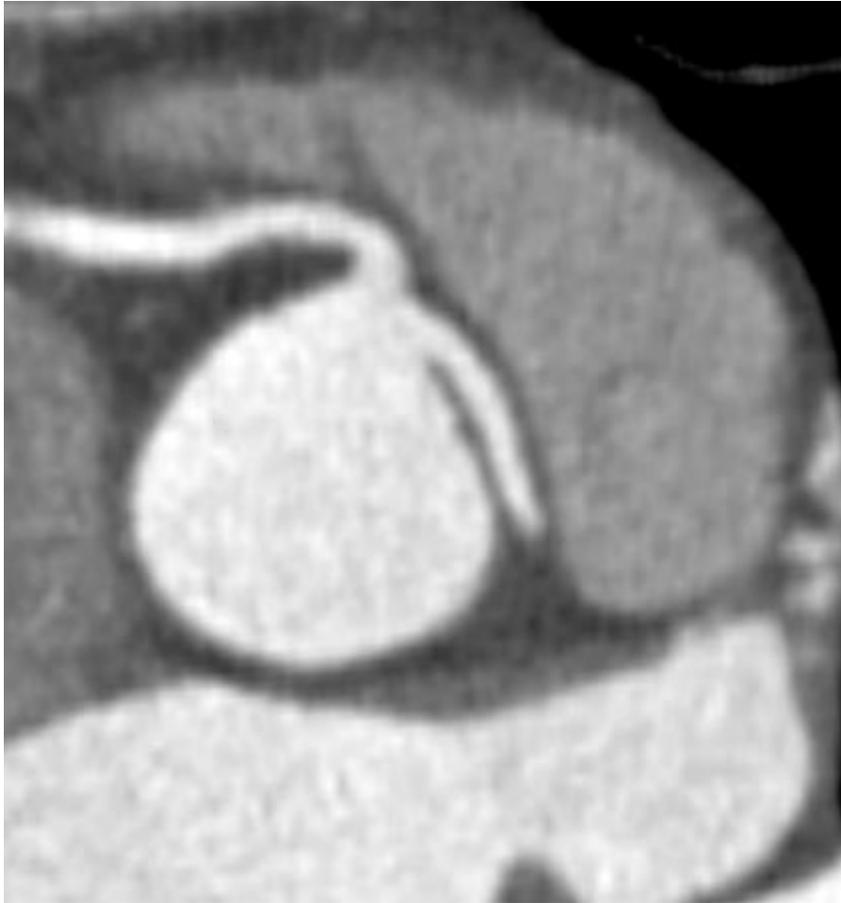

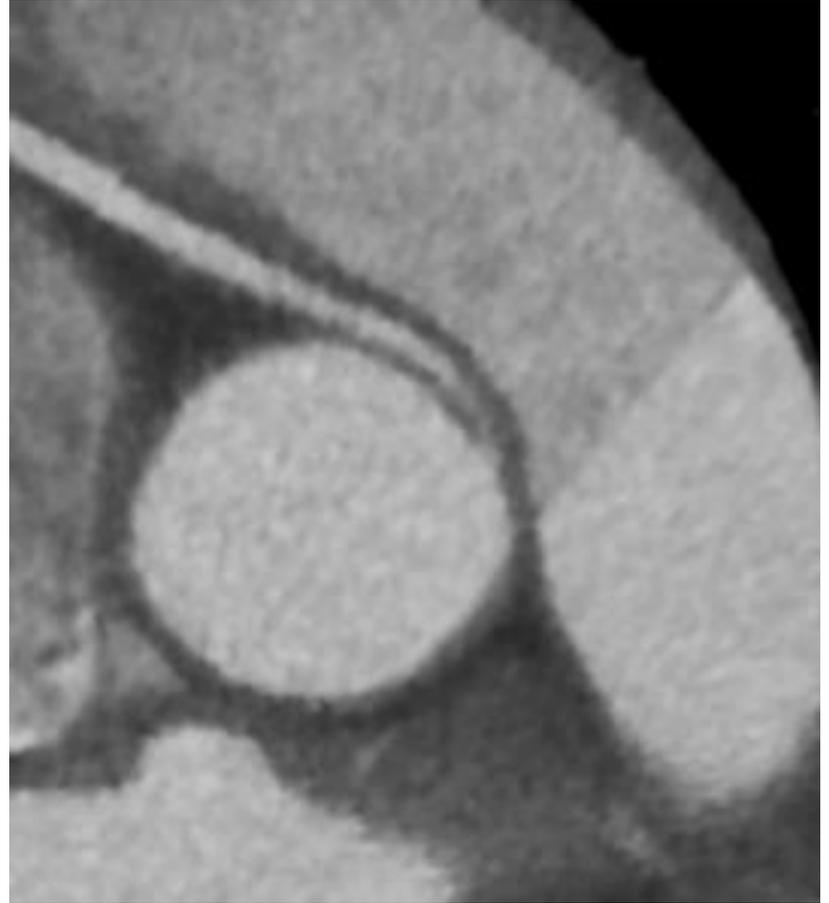

Connexion ectopique tronc commun

trajet rétropulmonaire



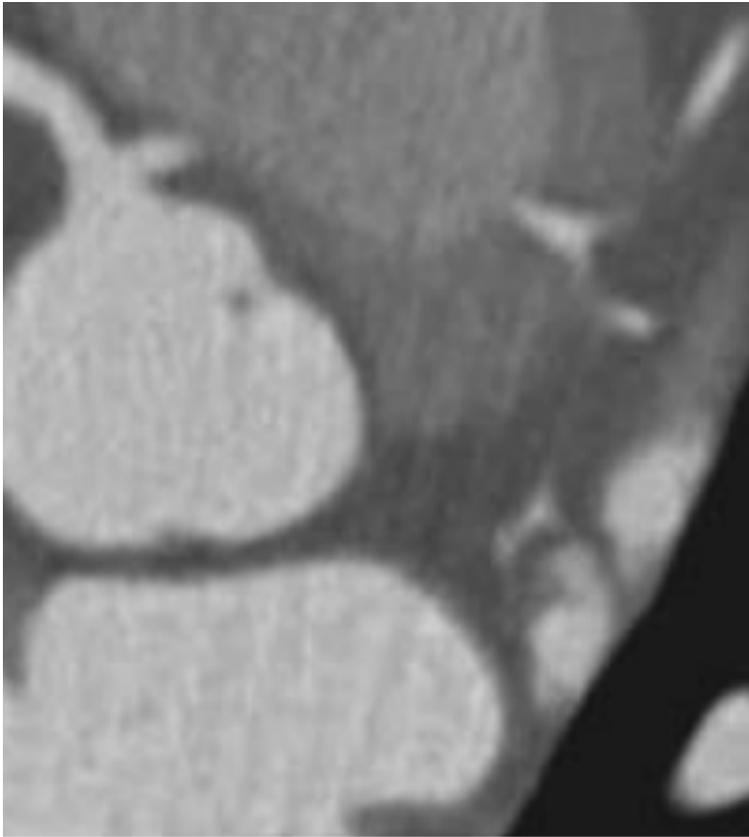

trajet préaortique

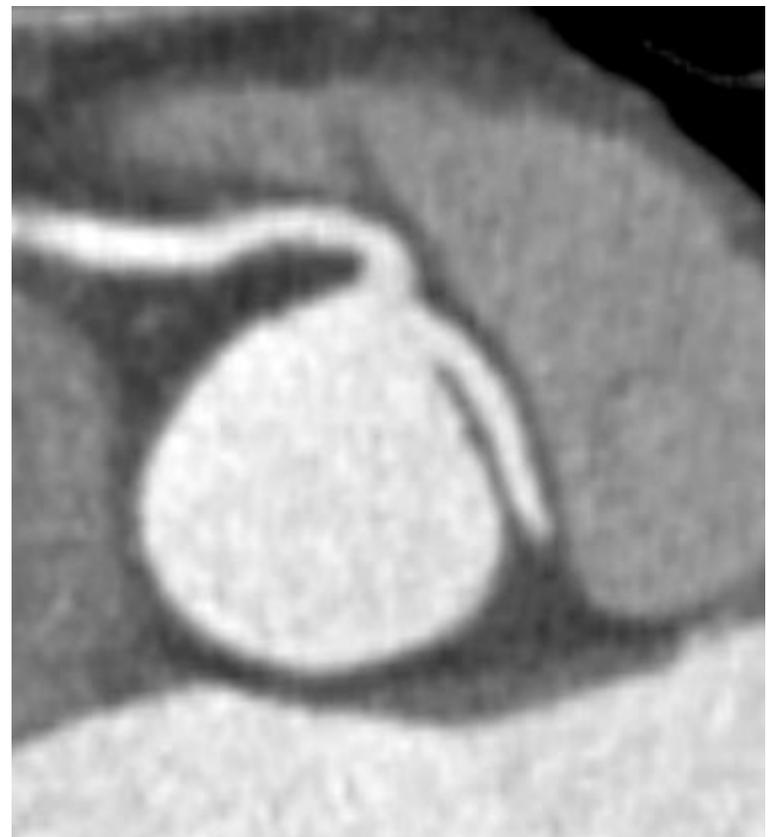

Connexion ectopique tronc commun

trajet rétropulmonaire

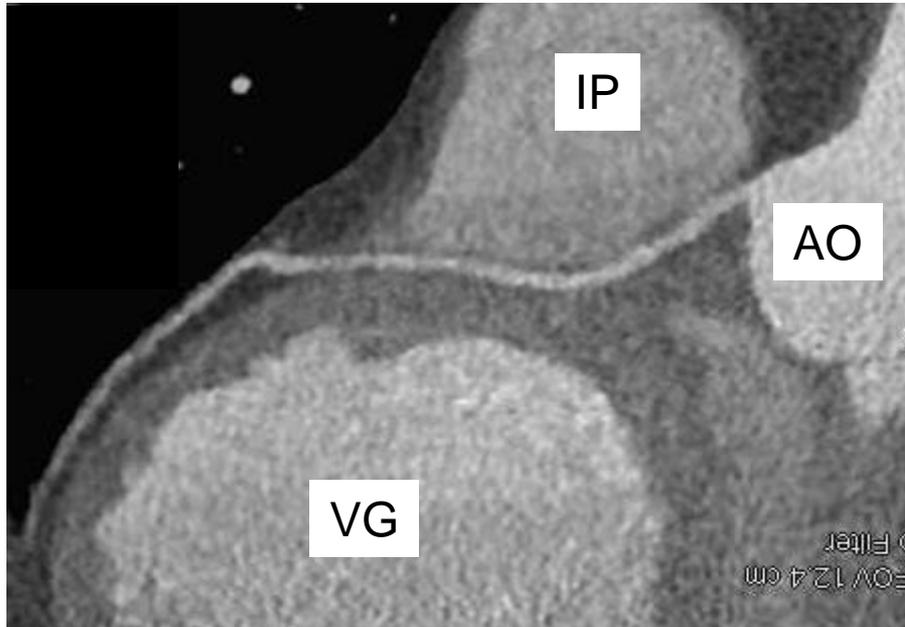

trajet préaortique



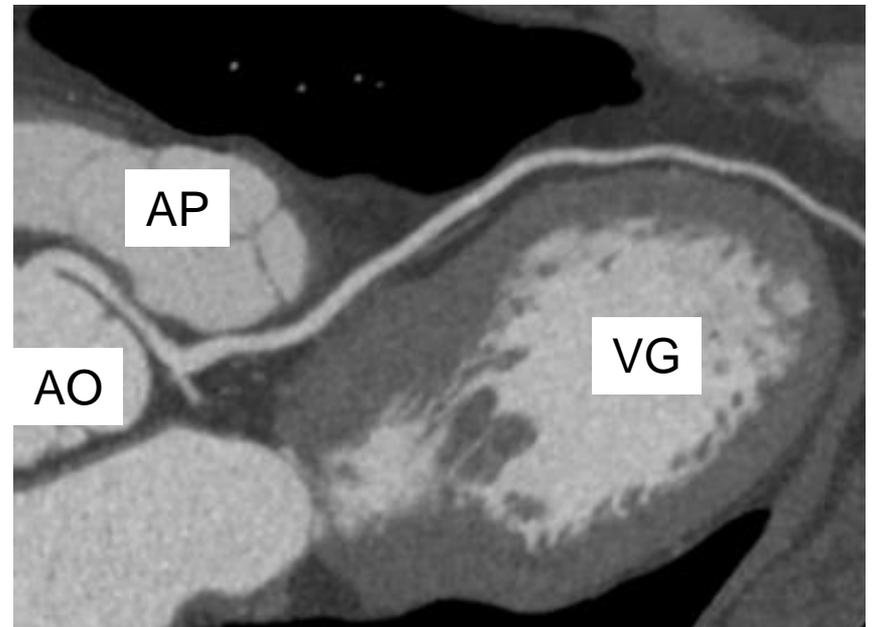

Classification d'une artère coronaire ectopique

trajet préaortique



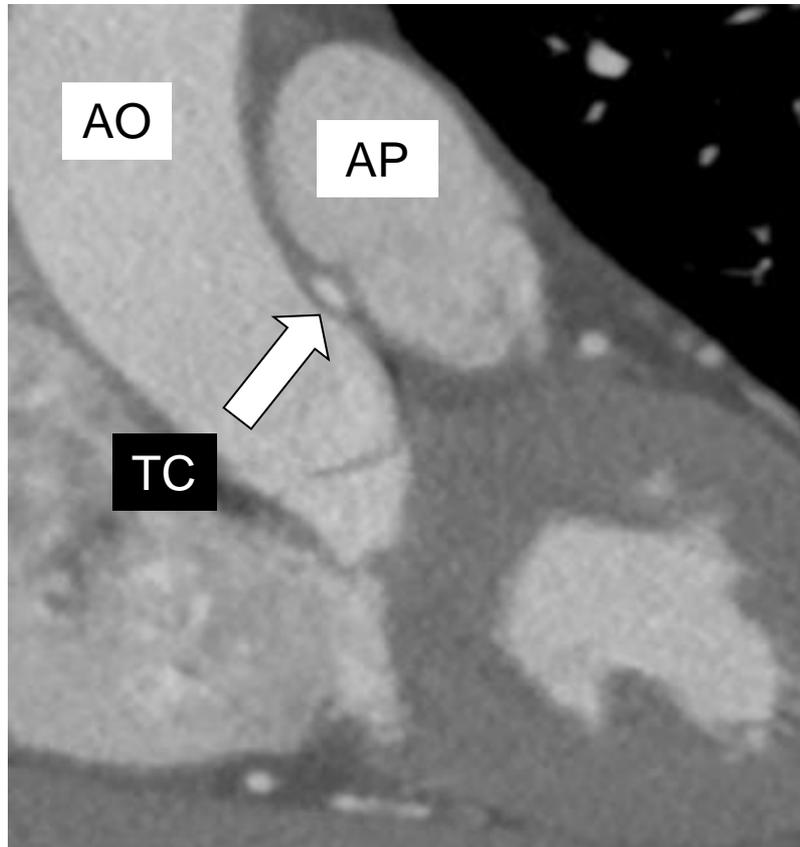

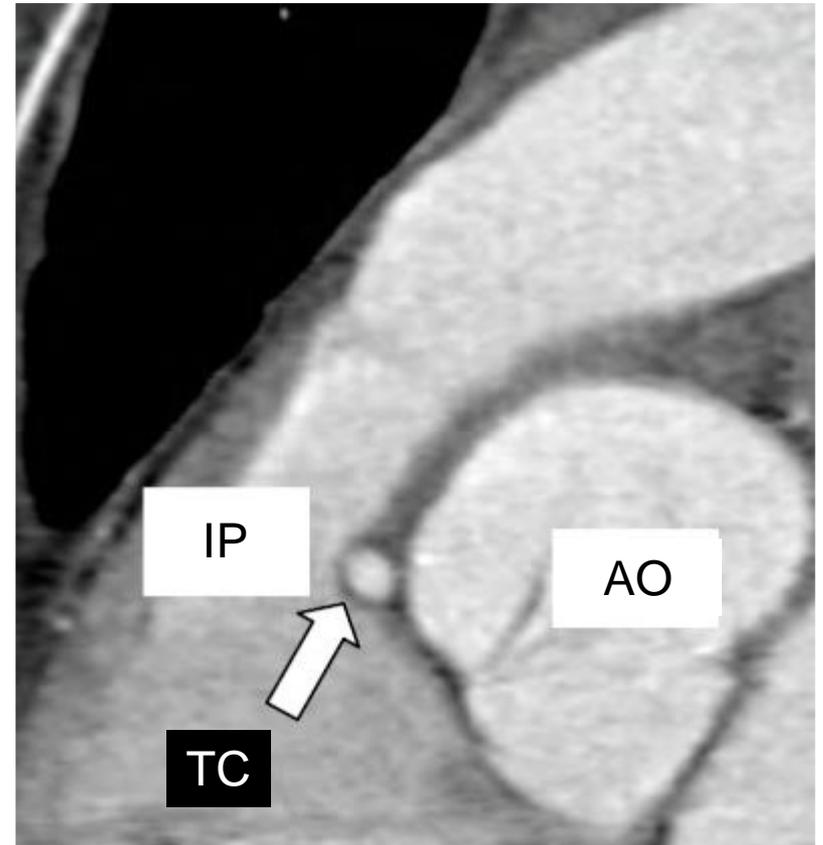

trajet rétropulmonaire



Registry

Interobserver variability in the classification of congenital coronary abnormalities: A substudy of the anomalous connections of the coronary arteries registry

TABLE 5 Interobserver variability for the assessment of a preaortic course ($\kappa = 0.497$, 95% CI, 0.40–0.59; $P < .05$)

		Angiographic committee		
		Preaortic course	Other courses*	Total
Investigators	Preaortic course	78	27	105
	Other courses ^a	63	275	338
	Total	141	302	443

^aIncluding undetermined course.

Prise en charge d'une artère coronaire ectopique à risque

pas de correction

correction

restriction sportive



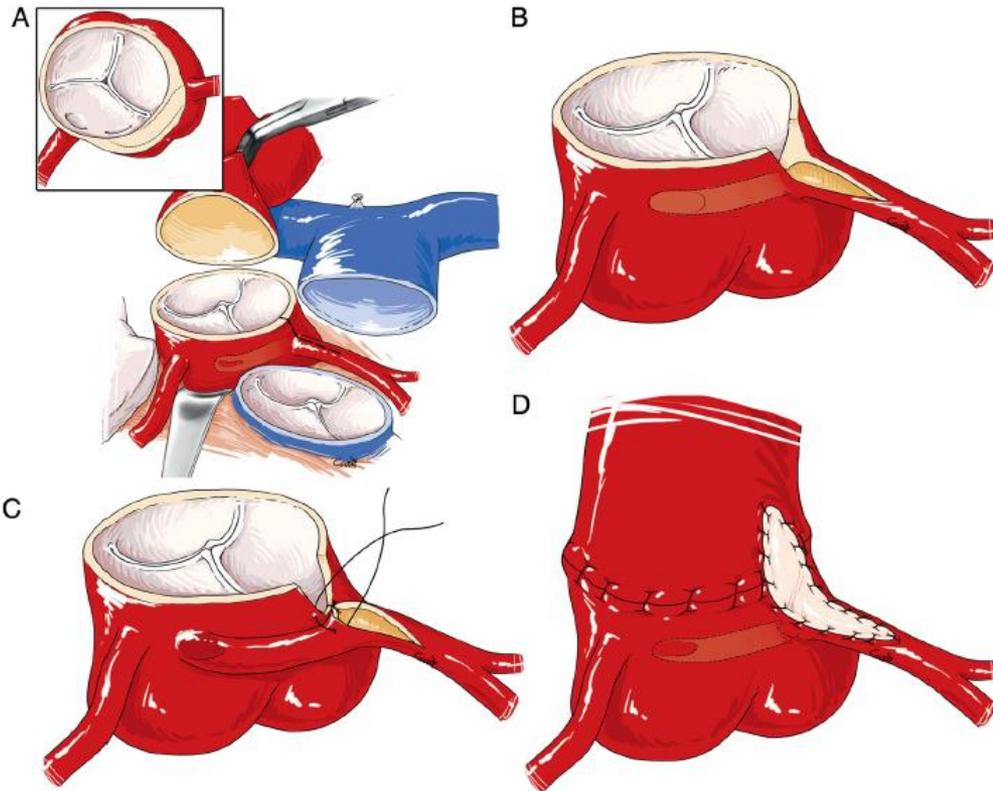

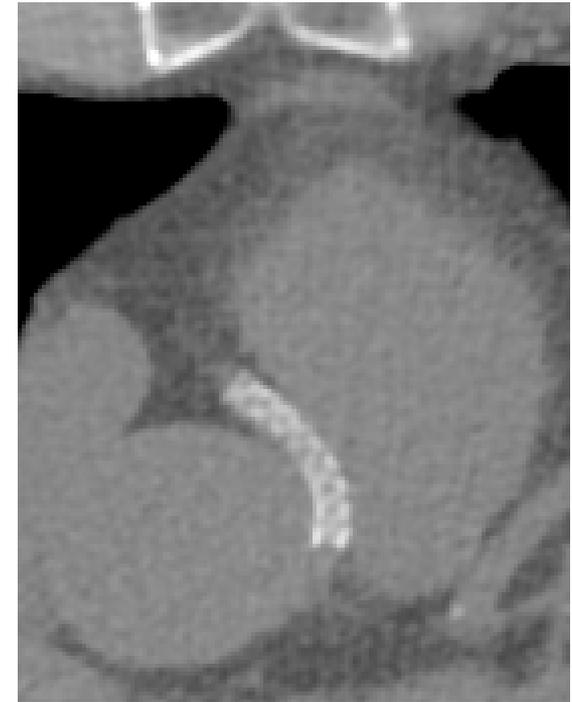

Activité du staff ANOCOR 2015 - 2017

